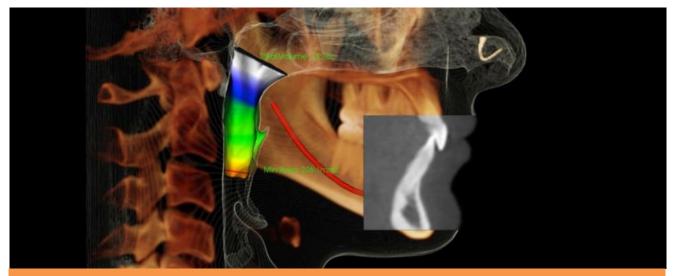

Okanagan's Dental Cone Beam CT Specialists

CONE BEAM CT AND IMPACTIONS

Presented By: Dr. Jack DeGruchy, DDS, FAGD



Better Imaging, Better Results. Call CDI today!



Okanagan's Dental Cone Beam CT Specialists

CONE BEAM CT AND IMPACTIONS

Presented By: Dr. Jack DeGruchy, DDS, FAGD



Better Imaging, Better Results. Call CDI today!



3D Rendering Full Volume 17x13.5

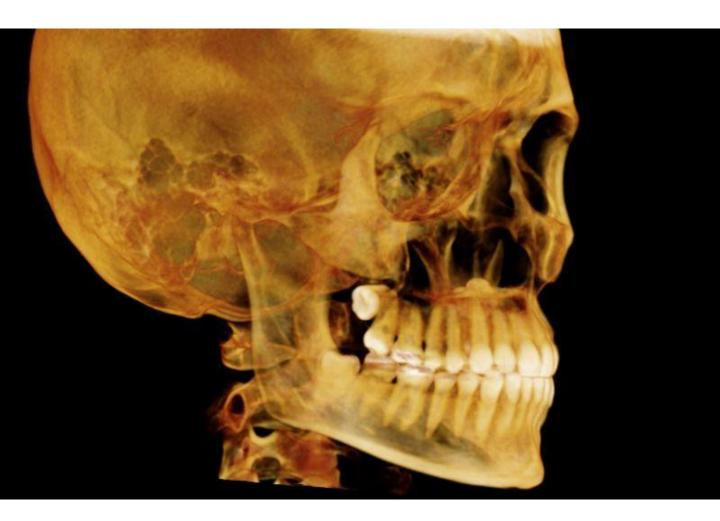

Better Imaging, Better Results. Call CDI today!



Maxillofacial/sinus modes

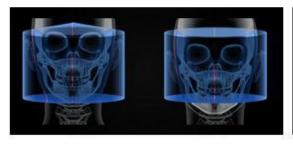

Facial 17 x 13.5 cm 300 μm – 20s

Sinus 17 x 11 cm 250 µm – 12s

Jaw modes

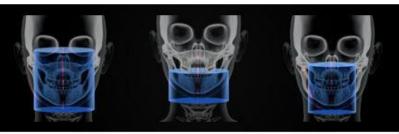

Dual jaw 10 x 10 cm 180 µm – 12s

Single jaw 10 x 5 cm 180 µm – 12s

Dual jaw 8 x 8 cm 200 µm – 20s

TMJ modes

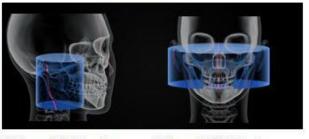

Unilateral TMJ 8 x 8 cm 200 µm – 20s

Bilateral TMJ 17 x 6 cm 180 µm – 12s

Focused-field modes

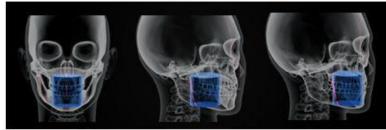

Incisive 5 x 5 cm 90 µm - 12 or 20s

Molar 5 x 5 cm 90 µm - 12 or 20s

Premolar 5 x 5 cm 90 µm - 12 or 20s

Better Imaging, Better Results. Call CDI today!



10x5 Maxillary or Mandibular Arch For Impacted Wisdom Teeth and Supernumeraries

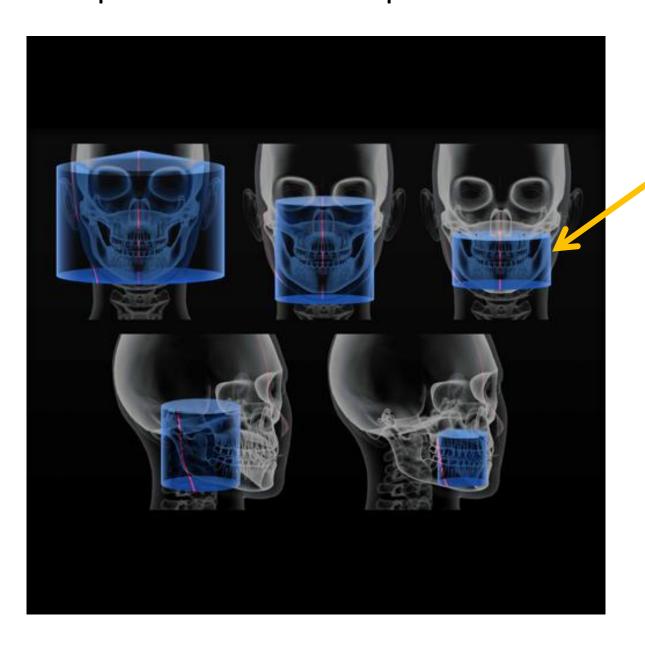



Wisdom Teeth and Impacted Bicuspids

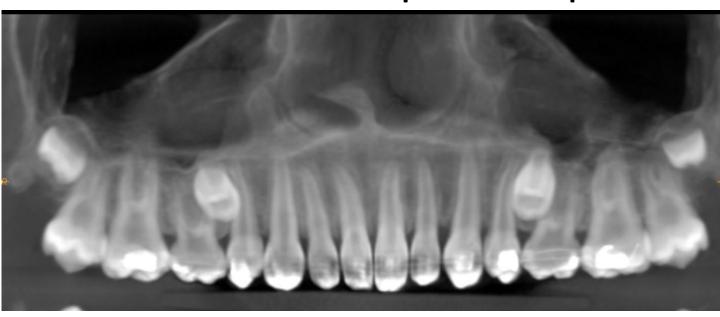

Generated Pan View 10x5 Maxillary



Impacted Wisdom Teeth with Nerve Tracing

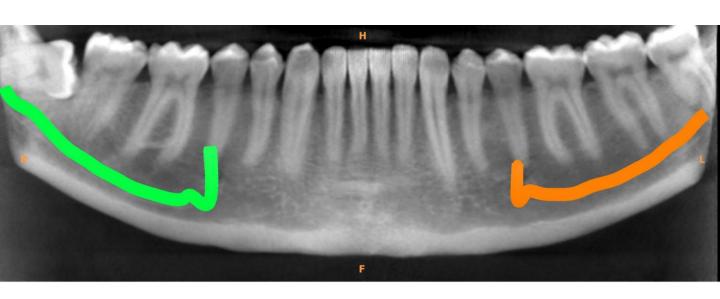

Generated Pan View 10x5 Mandibular

Better Imaging, Better Results. Call CDI today!



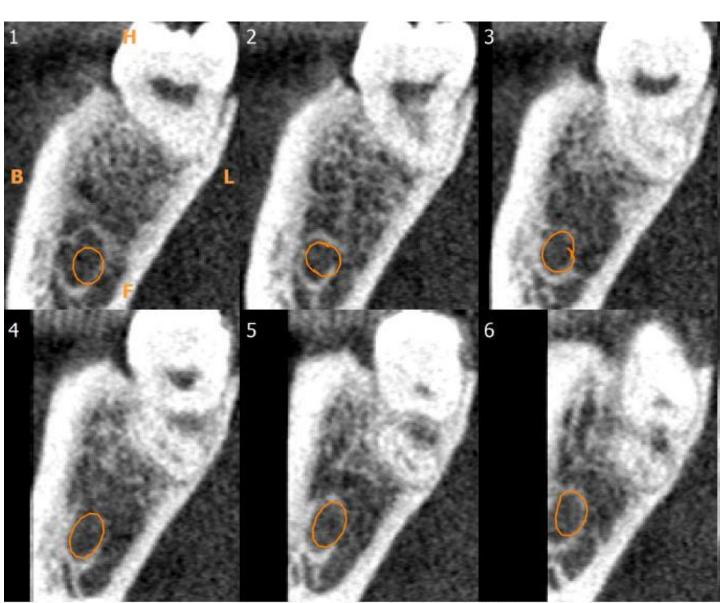

cross section slices 1 - 6 tooth #38



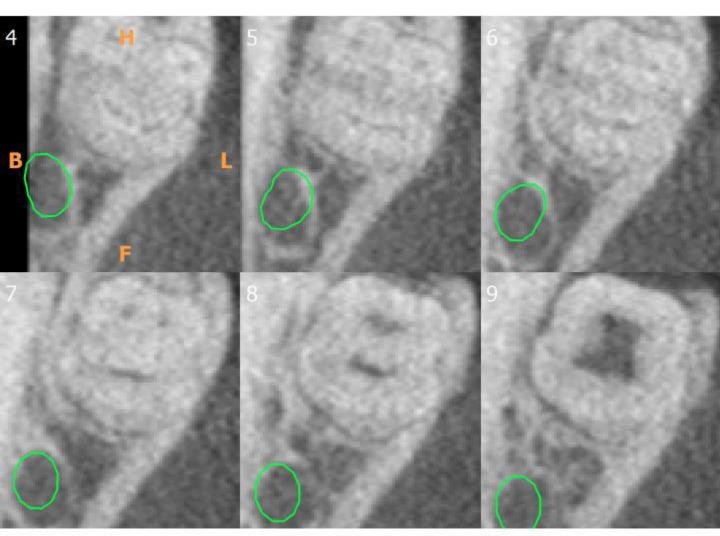

cross section slice 4 - 10 tooth #48



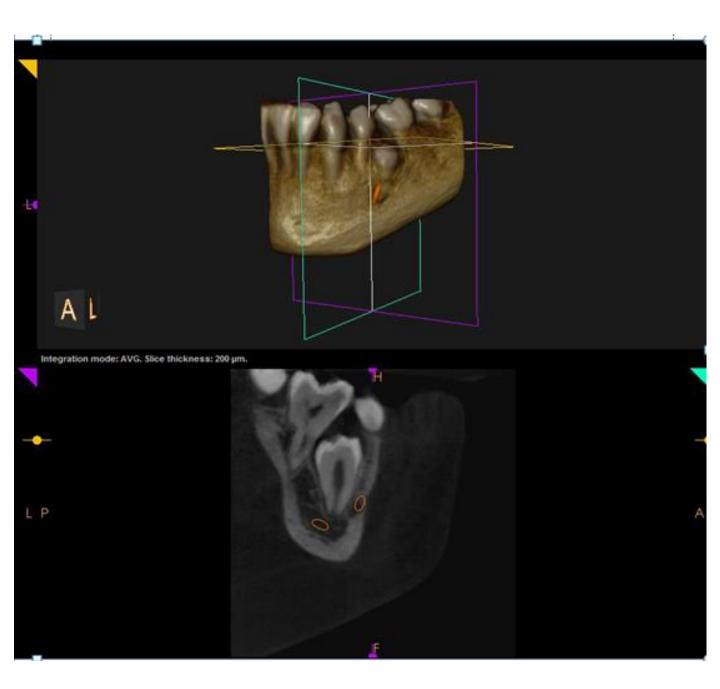

Impaction with Nerve Tracing Sagittal View



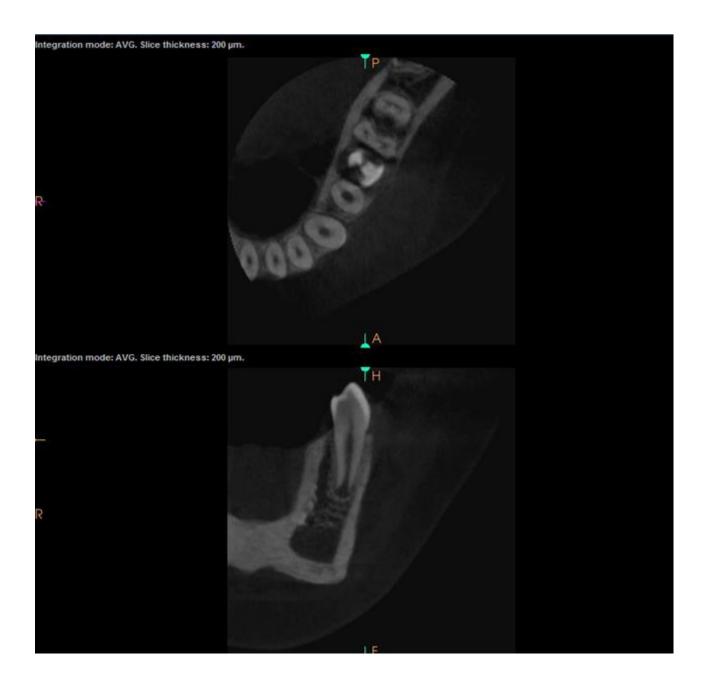

Impaction Axial View and Coronal View



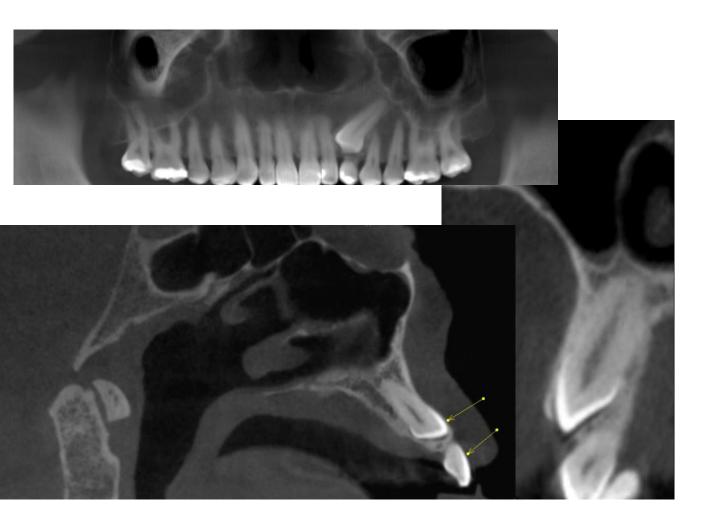

Impacted # 2.3 with selected views



Impacted #2.3 with measurements

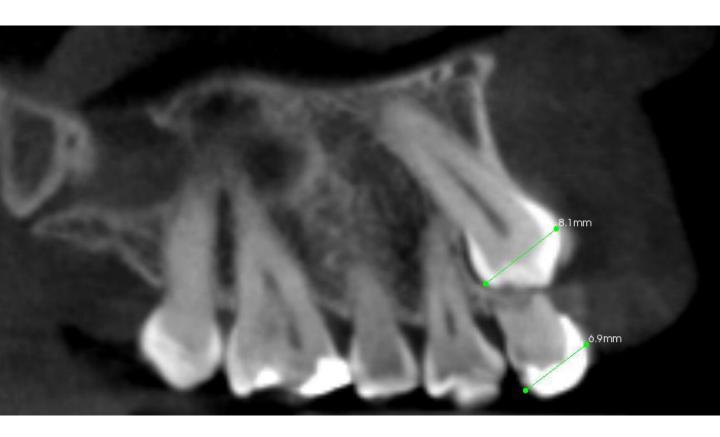



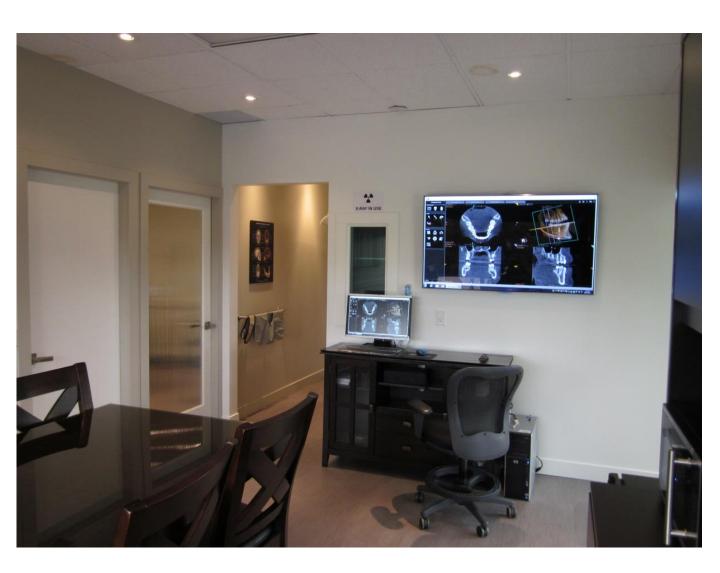

Better Imaging, Better Results. Call CDI today!